7/20/2020 Report Viewer



Owner's Copy

PennHIP Report

Referring Veterinarian: Dr Lonnie Davis Clinic Name: Troy Animal Hospital Email: info@troyanimalhospital.com Clinic Address: 34 S Weston Rd.

Troy, OH 45373

Phone: (937) 335-8387 Fax: (937) 339-7517

Patient Information

Client: Litz, Michael & Pamela Tattoo Num: Patient Name: Machete Patient ID: 70115

Reg. Name: Wekay's Machete N'Co Registration Num: PR22156401 PennHIP Num: 144375 Microchip Num: 072828566 Species: Canine **Breed: STANDARD POODLE**

Date of Birth: 14 Aug 2019 Age: 11 months

Sex: Male Weight: 47.8 lbs/21.7 kgs Date of Study: 17 Jul 2020 Date Submitted: 17 Jul 2020

Date of Report: 20 Jul 2020

Findings

Distraction Index (DI): Right DI = 0.35, Left DI = 0.30.

Osteoarthritis (OA): No radiographic evidence of OA for either hip.

Cavitation/Other Findings: No cavitation present.

Interpretation

Distraction Index (DI): The laxity ranking is based on the hip with the greater laxity (larger DI). In this case the DI used is 0.35.

OA Risk Category: The DI is between 0.31 and 0.49. This patient is at mild risk for hip OA.

Distraction Index Chart:

STANDARD POODLE

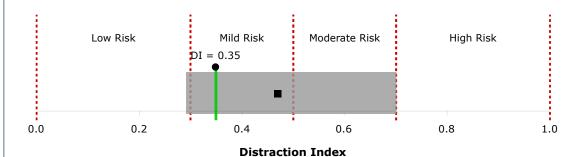

BREED STATISTICS: This interpretation is based on a cross-section of 3878 canine patients of the STANDARD POODLE breed in the AIS PennHIP database. The gray strip represents the central 90% range of DIs (0.29 - 0.70) for the breed. The breed average DI is 0.47 (solid square). The patient DI is the solid circle (0.35).

SUMMARY: The degree of laxity (DI = 0.35) falls within the central 90% range of DIs for the breed. This amount of hip laxity places the hip at a mild risk to develop hip OA. No radiographic evidence of OA for either hip.